

Generic Contrast Agents

Our portfolio is growing to serve you better. Now you have a *choice*.



[VIEW CATALOG](#)

AJNR

Celebrating 35 Years of the AJNR: July 1986 edition

AJNR Am J Neuroradiol 2021, 42 (7) 1358

doi: <https://doi.org/10.3174/ajnr.P6837>

<http://www.ajnr.org/content/42/7/1358.citation>

This information is current as
of May 15, 2025.

Celebrating 35 Years of the AJNR

July 1986 edition

Multiple Sclerosis: MRI and Clinical Correlation

Mary K. Edwards¹
Martin R. Farlow²
James C. Stevens²

Fifty-three consecutive patients with suspected multiple sclerosis were studied to determine if the extent of disease apparent on MRI correlated with the clinical severity of the disease. MRI images were evaluated and compared with an assessment of the patient's disability using three neurologic rating scales. The severity of the disease seen on MRI showed a strong statistically significant correlation ($p = 0.0001$) with two of the three methods of clinical evaluation and a significant correlation ($p < 0.01$) with the third rating scale. The severity of disease shown on MRI correlated only weakly ($p = 0.05$) with the length of time the patients had been symptomatic. Normal controls did not show any abnormality characteristic of multiple sclerosis on MRI or on neurologic exam.

MRI has been recognized as a major advance in the diagnosis and evaluation of patients with multiple sclerosis (MS) [1-4]. Many more lesions are detected by MRI than by CT, and MRI has proved to be helpful in establishing the diagnosis of MS in cases where the clinical diagnosis is not definite [5-7]. Although MRI has made MS easier to diagnose at an early stage [7], the correlation between MRI results and the clinical course and disability has been questioned [8, 9].

Subjects and Methods

Fifty-three patients with suspected MS were evaluated in the Department of Neurology at Indiana University using three different clinical scales. The patients were evaluated according to the McAlpine criteria as having either possible, probable, or definite MS [10]. The McAlpine criteria were converted to a numerical scale ranging from 1 (possible) to 3 (definite). Patients who did not qualify as having MS according to the McAlpine criteria were excluded from the study. The patients were also graded using the expanded disability status scale proposed by Kurtzke [11], which grades the patient's disability from 0 (normal) to 10 (death due to MS) at one-half step intervals. The Kurtzke scale is designed to grade the patient's functional disability. Cerebellar dysfunction, cranial nerve deficits, and difficulty ambulating are among



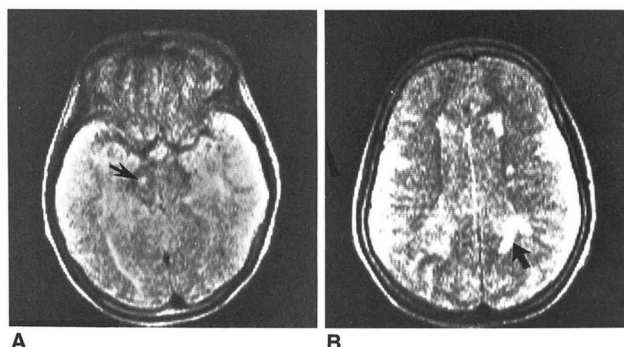

CT and MR of Angiomatous Malformations of the Choroid Plexus in Patients with Sturge-Weber Disease

Gary K. Stimac¹
Murray A. Solomon²
T. H. Newton²

Eight patients with Sturge-Weber disease (one patient), or both (one patient). CT scans of head and increased enhancement of the choroid and intracranial lesions. MRI showed similar findings. In six of eight cases of Sturge-Weber disease, the presence of angiomatous malformations of common finding in this disease.

Sturge-Weber disease is a neurocutaneous stain (nevus flammeus) of the face, an disease has been extensively reviewed in the of Sturge-Weber disease are various angiomatous. These angiomatous have been seen in the pancreas, adrenal glands, pituitary, globe, an angiomatous have been noted in the neuropath of two cases, in the radiology literature [13] that we studied, six showed enlargement choroid plexus on the side affected by the face. We believe the choroid plexus is commonly

Subjects and Methods

We reviewed eight cases of Sturge-Weber disease of the choroid plexus of the lateral ventricle with contrast material were performed using a GE on an Ohio Nuclear Delta CT scanner. A slice of the two patients, MRI using spin-echo multislice technique was performed with TR-2 sec, TE-28 and 56 mm thickness of 7 mm with a 3-mm interslice gap evaluated by at least two independent observers.

To determine whether the enhancement and extent of calcification of the choroid plexus in our patients was unusual, we examined CT scans of 107 patients who had no evidence of Sturge-Weber disease (most had experienced trauma or had metabolic disease). The transverse diameter of the calcification (on noncontrast scans) and the enhancement (on contrast scans) of the glomus of the choroid plexus was measured with Vernier calipers and was corrected for magnification. Because CT slices were contiguous and the object of measurement (calcification or enhancement) was dense, partial volume errors were not encountered in these measurements. The size of the glomus of the choroid plexus as identified by its intensity and by the anatomical borders at the trigone of the lateral ventricle was similarly measured on MR. Partial volume errors could occur in the measurement of the choroid plexus on MR scans due to the interslice gap of 3 mm, but in both our cases, the difference in size was obvious.



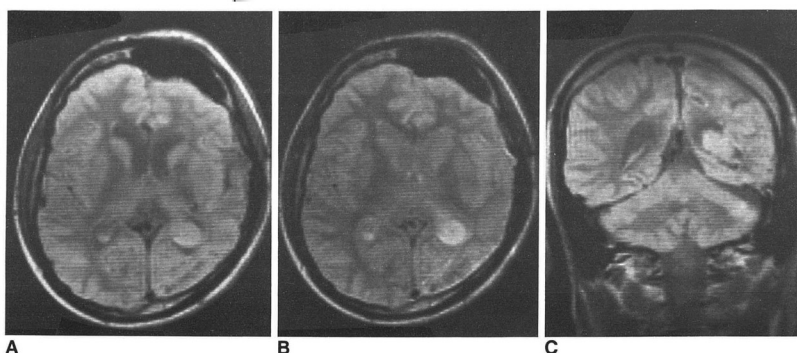

Received September 7, 1984; accepted after revision January 14, 1985.

¹ Department of Radiology, University of Washington, Seattle, WA 98195. Address reprint requests to G. K. Stimac.

² Department of Radiology, San Jose MRI Center, San Jose, CA 95128.

³ Department of Radiology, University of California, San Francisco, CA 94143.

AJNR 7:423-427, July/August 1986

0195-6108/86/0704-0423

© American Society of Neuroradiology